Diagram 7:
Intestinal
Villi - the
artery and vein
are connected
by a network
of capillaries.



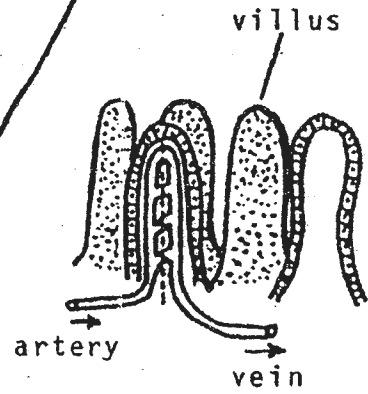

GLUE HERE



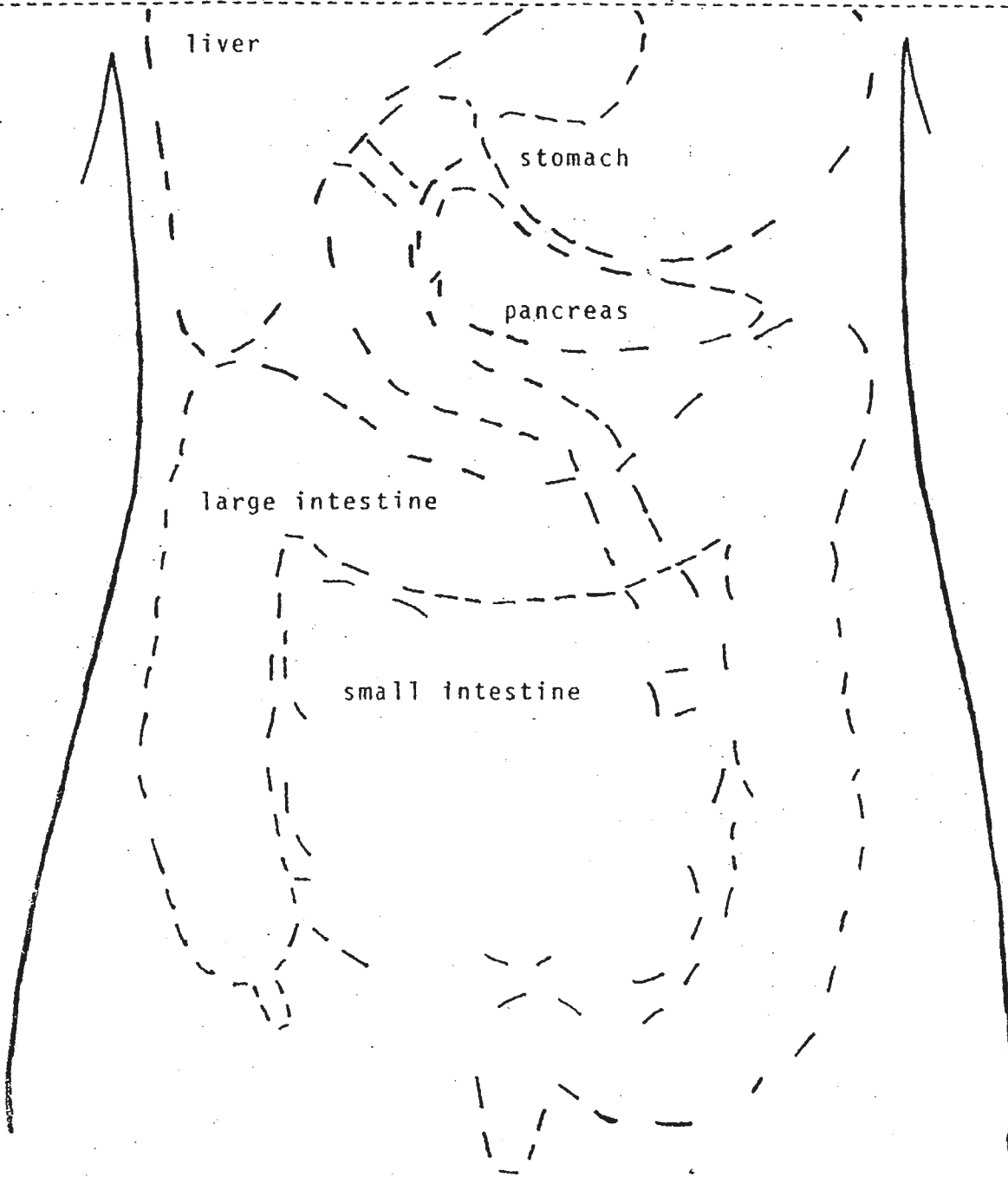

Activity Sheet 2
DIGESTIVE SYSTEM-Page 8)

pr. Christopher Lee Publ., 1978, Route 1, Box 582A, Houghton Lake, Mich. 48629

DIAGRAM 1:
Pancreas and Liver

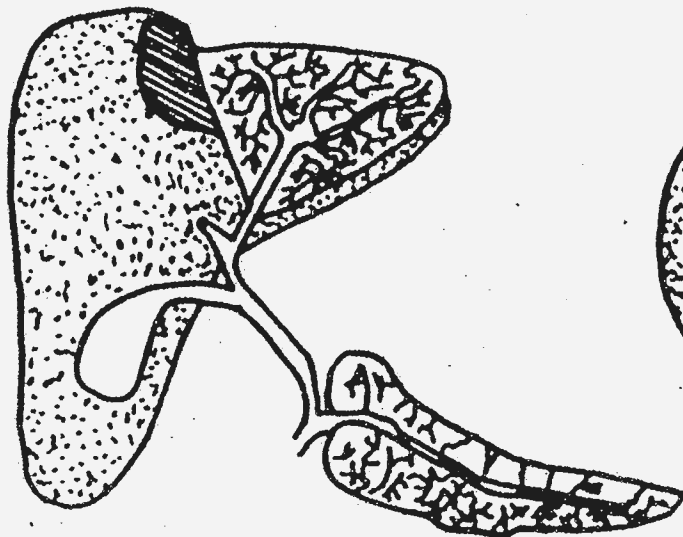

DIAGRAM 2:
Small Intestine



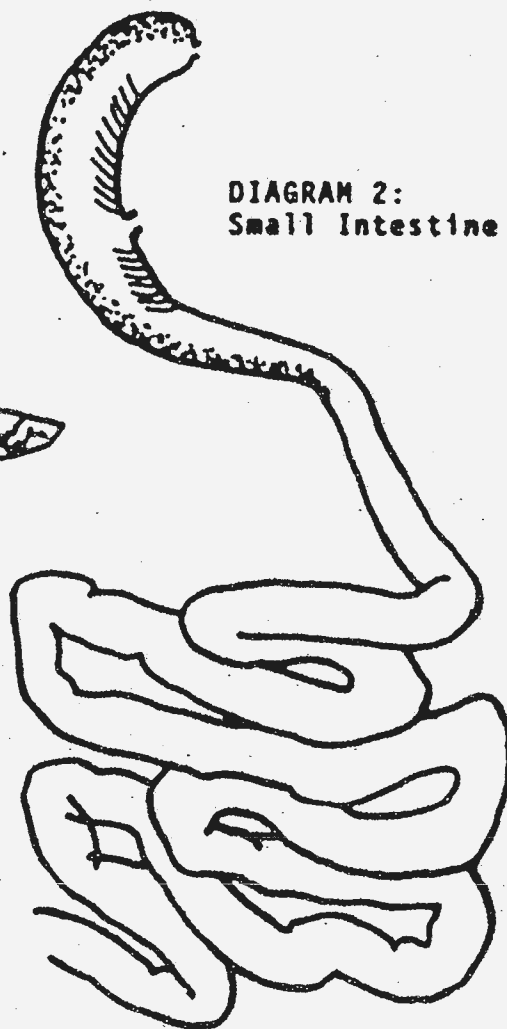

DIAGRAM 3:
Stomach



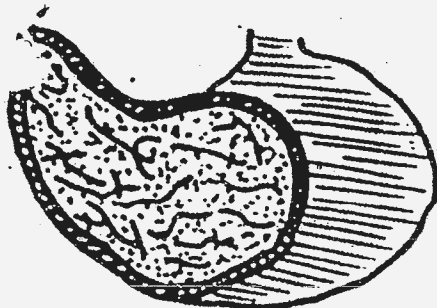

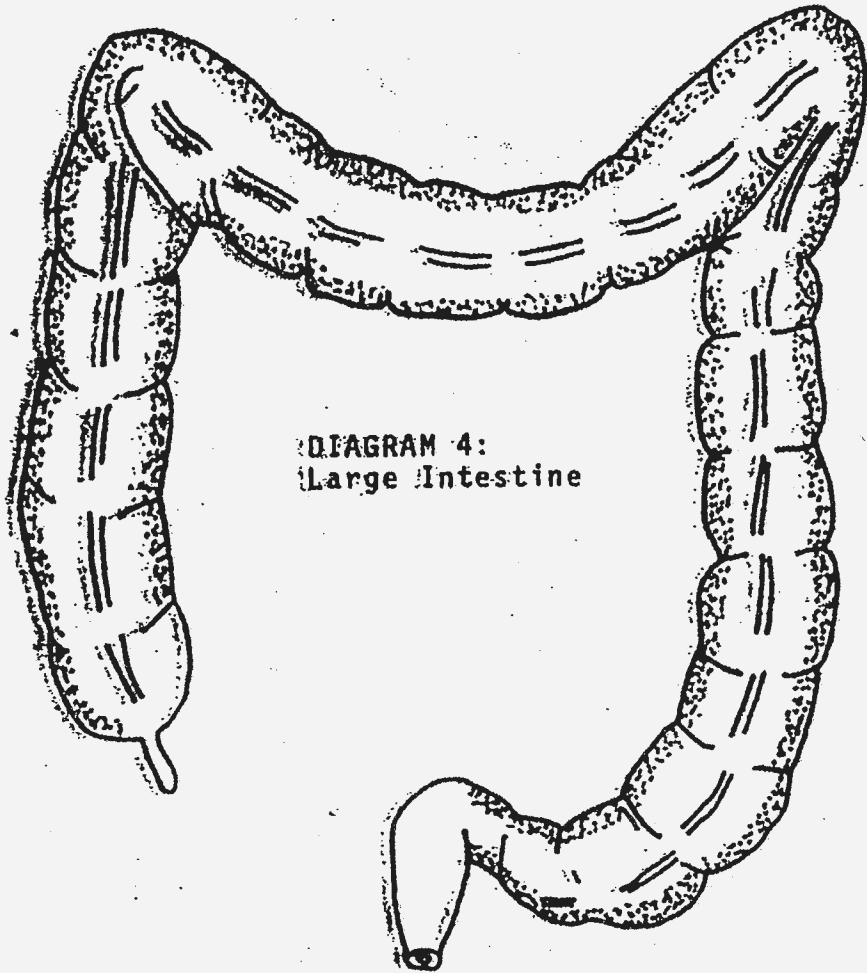

DIAGRAM 4:
Large Intestine

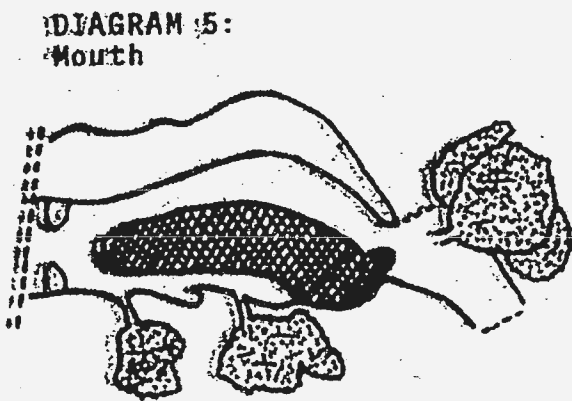

DIAGRAM 5:
Mouth



DIAGRAM 6:
Esophagus